



HAL
open science

Dental impact of anti-fibroblast growth factor 23 therapy in X-linked hypophosphatemia

Elis J Lira dos Santos, Kenta Nakajima, Julien Po, Ayako Hanai, Volha Zhukouskaya, Martin Biosse Duplan, Agnès Linglart, Takashi Shimada, Catherine Chaussain, Claire Bardet

► **To cite this version:**

Elis J Lira dos Santos, Kenta Nakajima, Julien Po, Ayako Hanai, Volha Zhukouskaya, et al.. Dental impact of anti-fibroblast growth factor 23 therapy in X-linked hypophosphatemia. *International Journal of Oral Science*, 2023, 15 (53), 10.1038/s41368-023-00259-8 . hal-04470279

HAL Id: hal-04470279

<https://universite-paris-saclay.hal.science/hal-04470279>

Submitted on 21 Feb 2024

HAL is a multi-disciplinary open access archive for the deposit and dissemination of scientific research documents, whether they are published or not. The documents may come from teaching and research institutions in France or abroad, or from public or private research centers.

L'archive ouverte pluridisciplinaire **HAL**, est destinée au dépôt et à la diffusion de documents scientifiques de niveau recherche, publiés ou non, émanant des établissements d'enseignement et de recherche français ou étrangers, des laboratoires publics ou privés.



Distributed under a Creative Commons Attribution 4.0 International License



ARTICLE OPEN

Dental impact of anti-fibroblast growth factor 23 therapy in X-linked hypophosphatemia

Elis J. Lira dos Santos¹, Kenta Nakajima², Julien Po¹, Ayako Hanai², Volha Zhukouskaya¹, Martin Biosse Duplan^{3,4}, Agnès Linglart⁵, Takashi Shimada⁶, Catherine Chaussain^{1,4} and Claire Bardet¹✉

Elevated fibroblast growth factor 23 (FGF23) in X-linked hypophosphatemia (XLH) results in rickets and phosphate wasting, manifesting by severe bone and dental abnormalities. Burosumab, a FGF23-neutralizing antibody, an alternative to conventional treatment (phosphorus and active vitamin D analogs), showed significant improvement in the long bone phenotype. Here, we examined whether FGF23 antibody (FGF23-mAb) also improved the dentoalveolar features associated with XLH. Four-week-old male *Hyp* mice were injected weekly with 4 or 16 mg·kg⁻¹ of FGF23-mAb for 2 months and compared to wild-type (WT) and vehicle (PBS) treated *Hyp* mice ($n = 3-7$ mice). Micro-CT analyses showed that both doses of FGF23-mAb restored dentin/cementum volume and corrected the enlarged pulp volume in *Hyp* mice, the higher concentration resulting in a rescue similar to WT levels. FGF23-mAb treatment also improved alveolar bone volume fraction and mineral density compared to vehicle-treated ones. Histology revealed improved mineralization of the dentoalveolar tissues, with a decreased amount of osteoid, predentin and cementoid. Better periodontal ligament attachment was also observed, evidenced by restoration of the acellular cementum. These preclinical data were consistent with the retrospective analysis of two patients with XLH showing that burosumab treatment improved oral features. Taken together, our data show that the dentoalveolar tissues are greatly improved by FGF23-mAb treatment, heralding its benefit in clinics for dental abnormalities.

International Journal of Oral Science (2023)15:53

; <https://doi.org/10.1038/s41368-023-00259-8>

INTRODUCTION

X-linked hypophosphatemia (XLH) is the most common cause of genetic rickets (1/20 000).¹ XLH occurs due to inactivating mutations of Phosphate-regulating Endopeptidase Homolog X-linked (PHEX),² resulting in increased circulating levels of Fibroblast Growth Factor 23 (FGF23), a bone-derived hormone that leads to renal phosphate wasting and inhibition of the endogenous synthesis of 1,25-(OH)₂-vitamin D₃. XLH manifests by short stature, leg bowing, bone pain, craniosynostosis, osteomalacia, higher prevalence of overweight and early obesity, and spontaneous dental abscesses.^{1,3,4} With aging, patients develop musculoskeletal pain and fatigue, osteoarthritis, pseudofractures, enthesophytes, hyperparathyroidism, progressive deafness and several oral manifestations including endodontic infections and higher susceptibility to periodontitis.^{5,6}

Oral manifestations in children and adults with XLH mainly result from abnormal dentin, cementum and alveolar bone mineralization as previously reported in humans^{4,6-8} and in the *Hyp* mouse model, the most studied model of the disorder.^{9,10} The conventional treatment, which aims to counteract the consequences of FGF23 excess, consists of oral phosphorus supplementation with multiple daily intakes to compensate for renal phosphate wasting and active vitamin D analogs, to counter the 1,25-(OH)₂-vitamin D₃

deficiency.¹¹ This treatment is commonly prescribed from early childhood to the end of growth.^{5,12} The outcomes of the conventional therapy vary depending on disease severity, age at start of treatment, treatment regimen and treatment adherence.^{5,11} In addition, it has been shown to improve oral manifestations by correcting dentin and cementum mineralization.^{6,7}

A recent and promising strategy conducted in clinical trials in children and adult patients downregulates FGF23 signaling using a monoclonal antibody against FGF23, called burosumab. In *Hyp* mice, anti-FGF23 therapy increases Cyp27b1 expression and suppresses Cyp24a1.¹³ Consequently, in treated *Hyp* mice, serum phosphate levels and 1,25-(OH)₂-vitamin D₃ are restored.^{13,14} Phase I, II and III studies provided the safety and effectiveness incentives of this approach¹⁵⁻¹⁸ leading thus to the approval of this treatment by the Food and Drug Administration in USA, by the European Medical Agency in Europe and by some national agencies. In some countries, burosumab is now prescribed for certain conditions for children and adults affected by XLH.¹² The therapy using FGF23 antibody was shown to improve growth and long bone osteomalacia in *Hyp* mice,¹³ and in humans.^{17,19,20} Our group recently reported a decrease in the incidence of dental abscesses in XLH children treated with burosumab for an average of 3.2 years compared to conventional treatment.²¹ However, a

¹Université Paris Cité, Institut des maladies musculo-squelettiques, Laboratory Orofacial Pathologies, Imaging and Biotherapies URP2496 and FHU-DDS-Net, Dental School, and Plateforme d'Imagerie du Vivant (PIV), Montrouge, France; ²R&D Division, Kyowa Kirin, Co., Ltd, 3-6-6 Asahi-machi, Machida-shi, Tokyo, Japan; ³Université Paris Cité, Institut Imagine, INSERM UMR 1163, Paris, France; ⁴AP-HP, Reference Center for Rare Disorders of the Calcium and Phosphate Metabolism, Dental Medicine Department, Bretonneau Hospital, GHN-Université Paris Cité, Paris, France; ⁵Paris-Saclay University, AP-HP, INSERM U1185, DMU SEA, Endocrinology and Diabetes for Children, Reference Center for Rare Diseases of the Calcium and Phosphate Metabolism, OSCAR filière, EndoRare, and BOND ERNs, Bicêtre Paris Saclay Hospital, Le Kremlin-Bicêtre, France and ⁶Medical Affairs Department, Kyowa Kirin, Co., Ltd, 1-9-2 Otemachi, Chiyoda-ku, Tokyo, Japan
Correspondence: Claire Bardet (claire.bardet@u-paris.fr)

Received: 22 July 2023 Revised: 3 November 2023 Accepted: 5 November 2023

Published online: 06 December 2023

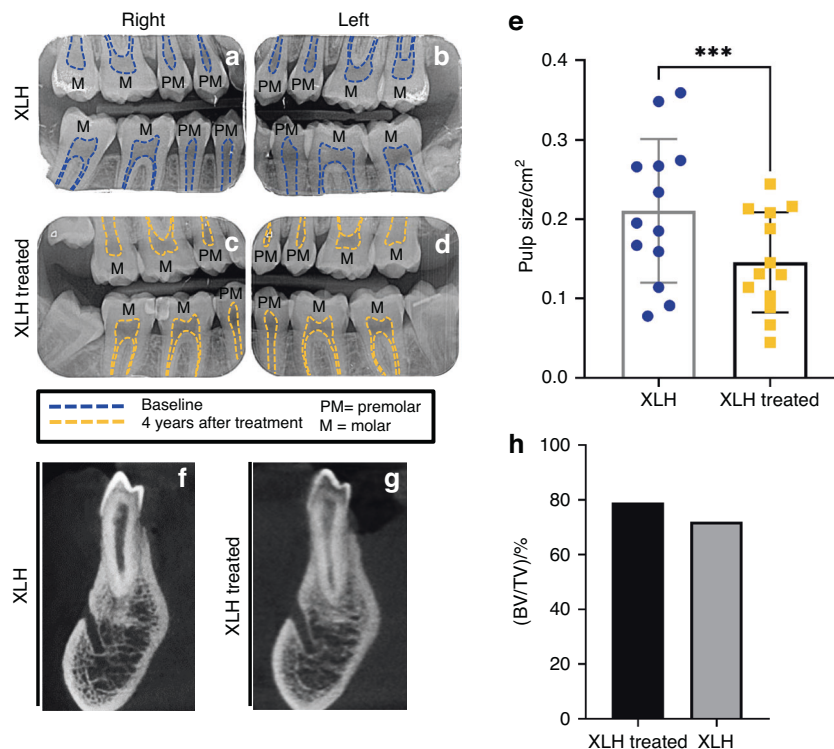

Fig. 1 Improved pulp chamber size and bone features in patients with XLH treated with burosumab. **a–d** Representative periapical radiographs of a 20-y-old female with XLH treated with burosumab for 4 years. Blue dotted lines delimitate pulp chamber; Yellow dotted lines highlight reduced pulp chamber sizes after treatment. **e** Measurements of pulp chamber. **f, g** Representative images of CBCT in the mandibular premolar region from a 49-year-old male with XLH before and after treatment with burosumab for 6 years. **h** Bone fraction (BV/TV) at baseline and following treatment

prospective case control study involving 10 children with XLH showed the persistence of enlarged pulp chambers, a hallmark feature of XLH, after 3 years of burosumab.²²

Furthermore, a preclinical study showed that treatment with a FGF23 antibody (Amgen) in *Hyp* mice had limited benefits on oral features.²³ Therefore, the impact of burosumab on dento-alveolar tissues is still matter of debate whereas this therapy is nowadays frequently prescribed.^{12,24,25} Here, we aimed to determine whether FGF23 antibody (FGF23-mAb) therapy improved the dental features associated with XLH in young *Hyp* mice.

RESULTS

Burosumab treatment in patients with XLH improves alveolar bone and dental features

We analyzed clinical data of two patients with XLH treated with burosumab for 4 and 6 years. The first patient, a 20-year-old female, was treated since the diagnosis at the age of 1 year with calcitriol and phosphorus, which was replaced by burosumab at the age of 16. At the onset of burosumab treatment, the patient exhibited enlarged pulp chambers. Measurements of pulp chamber size following this treatment showed a positive outcome on these features (Fig. 1a–e). The second patient, a 49-year-old male, was treated with calcitriol and phosphorus from 3 to 18 years of age. He resumed conventional treatment at 37 years of age, which was replaced by burosumab at 43 years of age. Evaluation of the bone fraction (BV/TV) showed an improvement during the time of burosumab treatment (Fig. 1f–h).

Dentinomalacia and enlarged pulp chambers are corrected by FGF23-mAb treatment in *Hyp* mice

We next explored the impact of the FGF23-mAb treatment in *Hyp* mice to assess whether the positive outcomes found on alveolar

bone and dental features in two adult patients with XLH treated with burosumab was also found in the mouse model of the disorder (Fig. 1). Micro-CT analyses showed that both doses of FGF23-mAb treatment significantly improved the dentin/cementum volume when compared to vehicle-treated animals ($P = 0.001$ for $4 \text{ mg}\cdot\text{kg}^{-1}$ and $P < 0.000$ for $16 \text{ mg}\cdot\text{kg}^{-1}$), reaching a volume comparable to WT (Fig. 2a, b). In contrast, no difference in terms of dentin/cementum density was found between the different groups.

We confirm micro-CT findings through histology on the 3-months old mice, showing that *Hyp* mice displayed abnormal first molar including thin dentin and widened predentin (Fig. 2c). Toluidine blue and Von Kossa stainings revealed enlarged predentin (PD) and erratic predentin-dentin border with interglobular dentin patterns in the molar crown and root in the same *Hyp* mice (Fig. 2c). In contrast, dentin mineralization and predentin width were fully restored in animals treated with the FGF23-mAb, whatever the dose (Fig. 2d). Enamel parameters measured in molars were not significantly different between genotypes or treatment groups (Supplementary Fig. 1). Same parameters through micro-CT analysis in the continuously growing mandibular incisors did not show significant differences between the 3 groups (Supplementary Fig. 2). Enlargement of pulp chambers was also restored in FGF23-mAb treated *Hyp* mice when compared with vehicle-treated *Hyp* mice ($P = 0.004$ 2, $P = 0.000$ 2, respectively) (Fig. 3a–e), which is consistent with the amelioration of pulp chamber size in the XLH patient treated with burosumab. Quite remarkably, the $16 \text{ mg}\cdot\text{kg}^{-1}$ dose allowed a complete recovery of the volume of the pulp chamber, reaching values similar to that of the WT mice (0.126 versus 0.09 mm^3 , $P = 0.196$ 3). Taken together, our data show that repeated treatment with FGF23-mAb at $4 \text{ mg}\cdot\text{kg}^{-1}$ or $16 \text{ mg}\cdot\text{kg}^{-1}$ improves the dentin mineralization and the pulp volume in young *Hyp* mice; interestingly, the higher

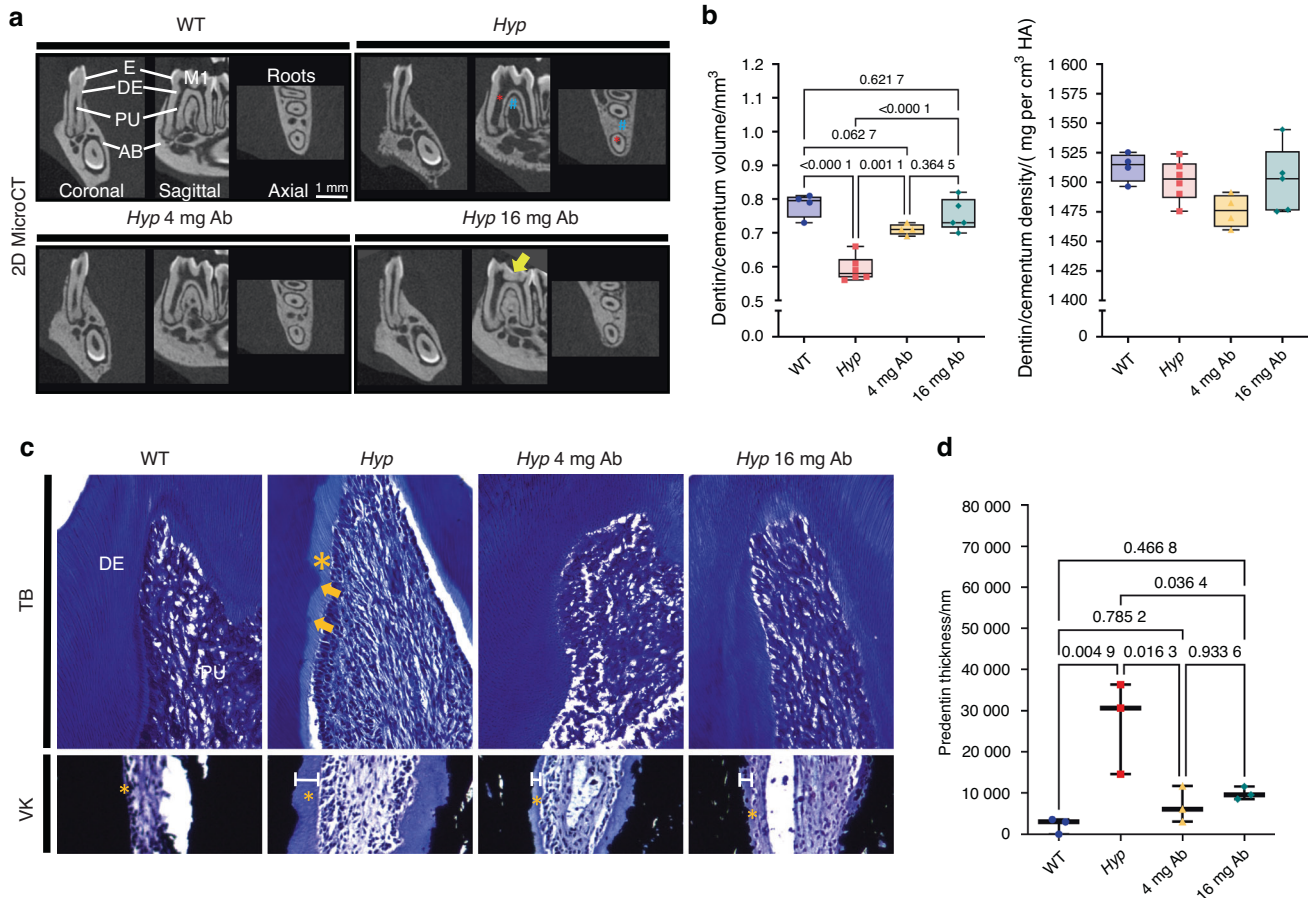

Fig. 2 Impact of FGF23-mAb therapy on dentin in 3-month-old *Hyp* mice. **a** Two-dimensional micro-computed tomography (mCT) shows mandibular first molar enamel (E), dentin (DE), pulp chamber (PC) and alveolar bone (AB). *Hyp* mice present enlarged pulp chamber (red asterisk), thin dentin and altered alveolar bone (blue hashtag). Treatment shows dentin formation (yellow arrow) with 4 or 16 mg·kg⁻¹ of FGF23-mAb. **b** Both concentrations of FGF23-mAb restored dentin/cementum volume, the higher concentration resulting in a rescue similar to WT levels. **c, d** Toluidine blue (TD) staining (crown region, upper panel) reveals wide predentin (PD) (yellow *) and erratic PD-DE border with interglobular DE patterns in vehicle treated *Hyp* mice (yellow arrows). DE and PD are fully normalized by FGF23-mAb treatment at a dosage of 4 mg·kg⁻¹ and 16 mg·kg⁻¹. Von Kossa (VK) staining (root region) highlights the reduced predentin and improved calcospherite fusion during dentin mineralization in 3 months old FGF23 treated *Hyp* mice

concentration results in a dentoalveolar rescue similar to the WT animals.

FGF23-mAb treatment improves the tooth anchorage apparatus in *Hyp* mice

Periodontitis is frequently reported in adult patients with XLH, even in young adults, mainly resulting from impaired tooth anchorage apparatus.^{6,9} Impact of FGF23-mAb on periodontium in *Hyp* mice was investigated as well by micro-CT and histology (Fig. 4). Masson's trichrome highlighted altered attachment of the periodontal ligament (PDL) in 3-month-old vehicle-treated *Hyp* mice (Fig. 4e–h); this specific feature was only partially present in FGF23-mAb treated mice. Picrosirius red staining under polarized light revealed highly disorganized PDL in *Hyp* mice (Fig. 4j) when compared to WT animals. Interestingly, in both groups of FGF23-mAb treated *Hyp* mice, this attachment was improved, as demonstrated by the functional orientation of the fibers together with no alteration in PDL thickness (Fig. 4i–l, m); this effect was more marked in the group of animals that received the 16 mg·kg⁻¹ dose of FGF23-mAb (Fig. 4n). *Hyp* mice showed an increased amount of non-mineralized matrix in the cellular cementum in comparison with WT and FGF23-mAb treated mice (Fig. 5a–d). Quantification further revealed a complete rescue of the cellular cementum mineralization in mice treated with both FGF23-mAb doses (Fig. 5e, f).

The examination of the alveolar bone by micro-CT showed that *Hyp* animals treated with both doses of FGF23-mAb presented significantly increased bone volume fraction (BV/TV), bone mineral density (BMD), and tissue mineral density (TMD) (Fig. 6a, b) when compared to vehicle-treated *Hyp* mice. BV/TV of FGF23-mAb treated *Hyp* mice was similar to that of WT mice whatever the dose of the antibody ($P=0.1253$, $P=0.9435$, respectively). Furthermore, the analysis of the alveolar crest region demonstrated massive osteoid reduction after treatment with 4 mg·kg⁻¹ or 16 mg·kg⁻¹ of FGF23-mAb and therefore significant rescue of the alveolar crest mineralization (Fig. 7a–e).

Treatment with FGF23-mAb corrects osteocyte number and reduces alveolar bone defects in *Hyp* Mice

Examination by Von Kossa staining of the entire jawbone on frontal sections made at the level of the first molar furcation showed a 20% increase in the amount of osteoid (green color) versus fully mineralized bone (in red) in *Hyp* mice when compared to WT (Fig. 8a, b). In *Hyp* mice treated with both FGF23-mAb doses, we observed a dramatic decrease in osteoid accumulation, as well as improved bone mineralization similar to that of WT mice (Fig. 8a–e), consistent with our micro-CT measurements (Fig. 6a, b). We next calculated the number of osteocytes in the alveolar crest in the different groups of animals and were able to show that vehicle-

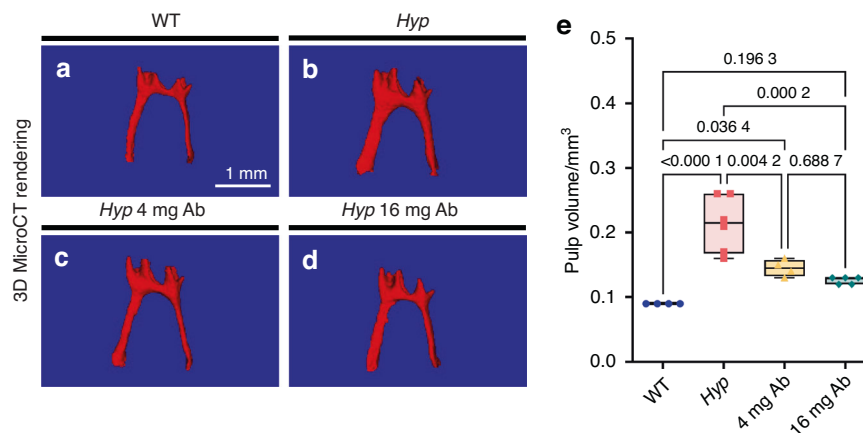

Fig. 3 Impact of FGF23-mAb therapy on pulp in *Hyp* mice. **a–e** Three-dimensional micro-computed tomography (mCT) shows that enlargement of pulp chambers was also improved with a reduced pulp volume in treated *Hyp* mice

treated *Hyp* mice and 4 mg·kg⁻¹ FGF23-mAb treated *Hyp* mice displayed a lower osteocyte number (N.Ot) in comparison to WT animals. In contrast, the number of osteocytes was fully recovered in *Hyp* mice treated with 16 mg·kg⁻¹ of FGF23-mAb (Fig. 8f–j).

Expression of alveolar bone and acellular cementum markers is restored by FGF23-mAb treatment

We next evaluated osteopontin (OPN) and bone sialoprotein (BSP) expression in the *Hyp* anchorage apparatus, as these proteins are known as classical markers for cementum and bone^{26,27} (Fig. 9). As expected, strong and continuous OPN (Fig. 9a, b) and BSP (Fig. 9e, f) immunolabelings were observed along the molar root in the acellular cementum of WT mice whereas these labelings were fainter and disrupted in *Hyp* mice; this is consistent with the abnormal acellular cementum previously reported in humans with XLH⁶ and in *Hyp* mice.⁹ In animals treated with both FGF23-mAb doses the localization and the intensity of OPN and BSP immunolabeling was improved (Fig. 9c, d, g, h, respectively), with a pattern similar to that of WT mice for the higher dose of FGF23-mAb treatment.

In the alveolar bone, OPN immunolabeling was seen at the bone surface and in the vicinity of osteocyte lacunae in WT animals. In the vehicle-treated *Hyp* mice, this staining was prominently localized in the bone extracellular matrix. The FGF23-mAb treated *Hyp* mice showed persistent accumulation of OPN in the alveolar bone crest (Supplementary Fig. 3). Both FGF23-mAb treatment doses restored the localization of OPN at the bone surface and around osteocytes in *Hyp* mice (Fig. 9a–d). BSP staining in the alveolar bone of *Hyp* mice showed a pattern of erratic distribution in the extra cellular matrix compared to WT mice as reported by others²⁸; this irregular distribution was partially corrected in *Hyp* mice treated with both FGF23-mAb doses (Fig. 9e–h).

DISCUSSION

Our study demonstrates that repeated FGF23-mAb injections in young *Hyp* mice, the murine model that replicates the skeletal features associated with XLH, improves dentin and alveolar bone mineralization.^{9,28–30} FGF23-mAb markedly improved dentin mineralization of the first molar, as evidenced by a decrease in the predentin width and a correction of the volume of the pulp chambers, two hallmarks features of XLH.⁴ Furthermore, FGF23-mAb treatment attenuated the periodontal tissues defects reported in the XLH acellular cementum,^{28,31} improved the PDL attachment and the cellular cementum mineralization with a decrease in non-mineralized cementum (cementoid). In addition, FGF23-mAb therapy restored the alveolar bone microarchitecture

parameters, decreased the amount of osteoid tissue, and promoted bone mineralization. Noteworthy, the improvement of these features was greater in *Hyp* mice treated with the highest dose of FGF23-mAb. In other words, *Hyp* mice treated with 16 mg·kg⁻¹ of FGF23-mAb exhibited a complete rescue of the dentoalveolar tissue defects related to XLH. Hence, these findings support the efficacy of the FGF23-mAb therapy in *Hyp* mice on the dentoalveolar tissues and show that these outcomes are dose-dependent, as previously demonstrated for the rest of the skeleton.¹³ This suggests that FGF23-mAb treatment may improve dentin features not only in juvenile^{16,21} but also in young adults, as supported by both our murine and clinical data. Our study also showed that the first molar of the *Hyp* mice is a robust model to study tooth mineralization rather than the continuously growing incisor, as it exhibits most of the dental features previously reported in patients with XLH.^{6,32}

A recent study analyzed the impact of XLH treatments on dentoalveolar tissues in *Hyp* mice, including a therapy targeting FGF23.²³ In contrast with the positive outcomes reported here, this therapy showed a limited impact on alveolar bone and dental features, failing to demonstrate additional benefits compared to 1,25-(OH)₂-vitamin D₃ treatment. These discrepancies might be due to important differences between the two studies, such as dose and origin of the antibody (35 mcg/g; Amgen, Thousand Oaks, CA in 27), and age at onset and duration of the treatment (from 2 days to 35 days after birth, 3 times a week with the FGF23-blocking antibody).²³ Notably, the antibody administered in our study is the one used to develop burosumab and our clinical data further support the positive impact on dental and bone tissues (Fig. 1). There are currently two treatment options for XLH available in the clinic: (1) conventional treatment consisting of supplementation of phosphorus and active vitamin D analogs and (2) burosumab, which directly targets the elevation of FGF23. The therapeutic strategies and targets are different, but both seem to provide different degrees of improvement regarding dental and alveolar bone tissues.²³ In the future, it is recommended that the evaluation of different treatments be continued in the same animal studies to provide more reliable comparisons.

Our results demonstrated increased dentin volume as an outcome of FGF23-mAb treatment while dentin density was not improved in treated *Hyp* mice. This may be due to the fact that part of the molar dentin formed before the onset of treatment and that its total density is not fully rescued by the treatment as, contrary to bone, dentin is not remodeled.³³ Together with qualitative observations, quantitative analysis of dentin mineralization might provide further clues on whether or how dentin is involved in the development of abscesses. Given the fact that FGF23-mAb promoted consistent improvements in *Hyp* mouse

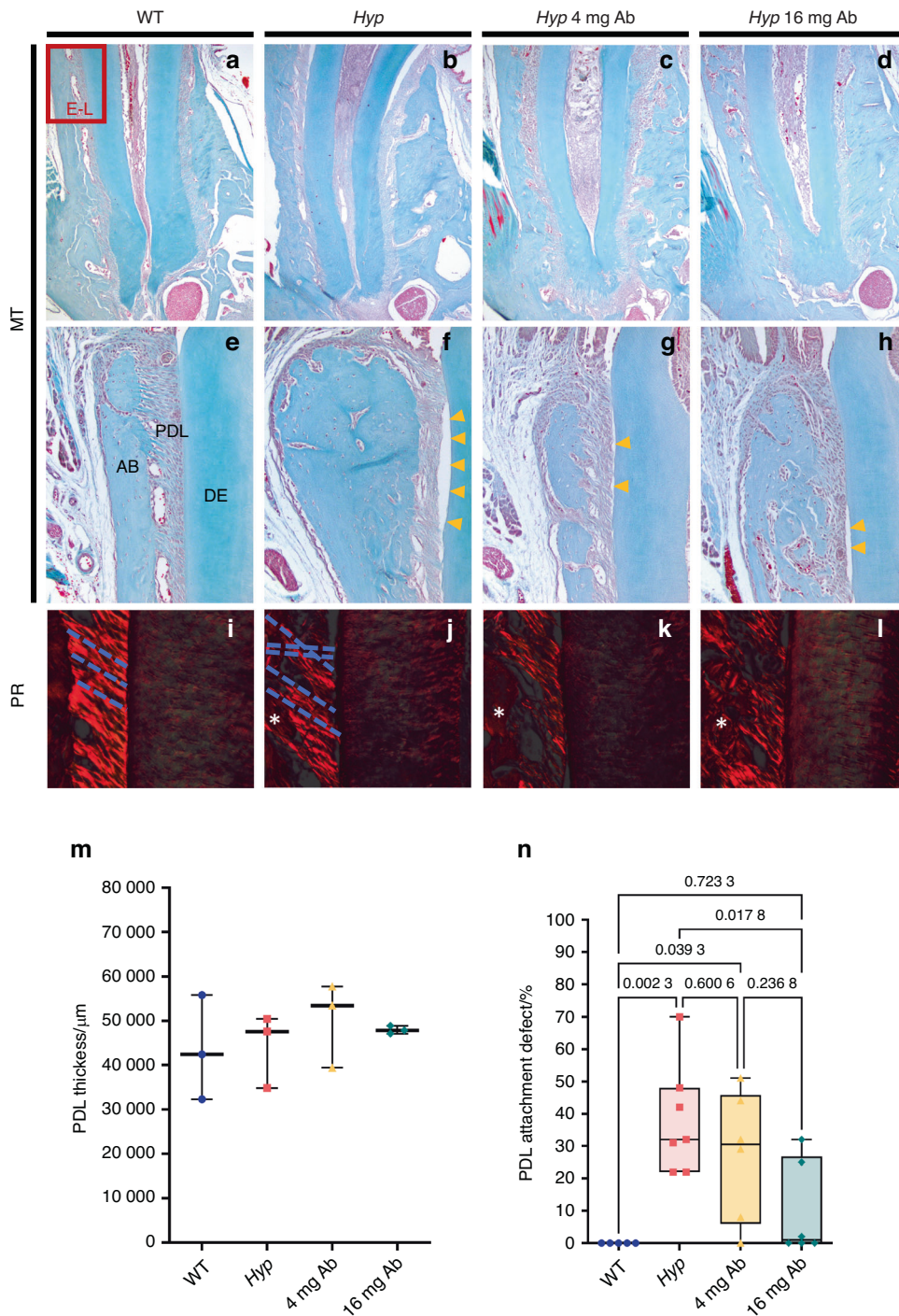

Fig. 4 Histological analyses of the impact of FGF23-mAb therapy on the periodontal ligament in 3-month-old *Hyp* mice. **a–h** Masson's Trichrome (MT) staining revealed decreased periodontal ligament attachment in *Hyp* mice. **f–h** Yellow arrowheads indicates defective Periodontal ligament (PDL) attachment. **i–l** Picosirius red (PR) staining viewed under polarized light microscopy emphasizes highly organized periodontal ligament (PDL) fibers in wild-type (WT) mice (blue dotted line). **m, n** *Hyp* mice have a loss of PDL fiber organization and no alteration in PDL thickness, and higher dose treatment improved functional attachment between acellular cementum (AC) and alveolar bone (AB)

dentin formation, burosumab administration might be associated with decreased dental abscesses, as recently indicated in a monocentric clinical trial.²¹ Abnormal dentin mineralization together with enlarged pulp chambers is considered as the main culprit for the high incidence of dental abscesses in XLH patients.^{33–36} The randomized phase 3 clinical trials conducted in children³⁷ or in adults³⁸ with XLH did not report the benefit of

burosumab on the dental abscess. However, it is important to note that patients were treated with burosumab for a short period of time during these clinical trials (64 weeks and 24 weeks, respectively). Therefore, the dental infections reported in these trials occurred on teeth that mineralized long before the onset of burosumab treatment. Interestingly, a post hoc analysis of the pediatric clinical trial³⁷ reported that the group of young children

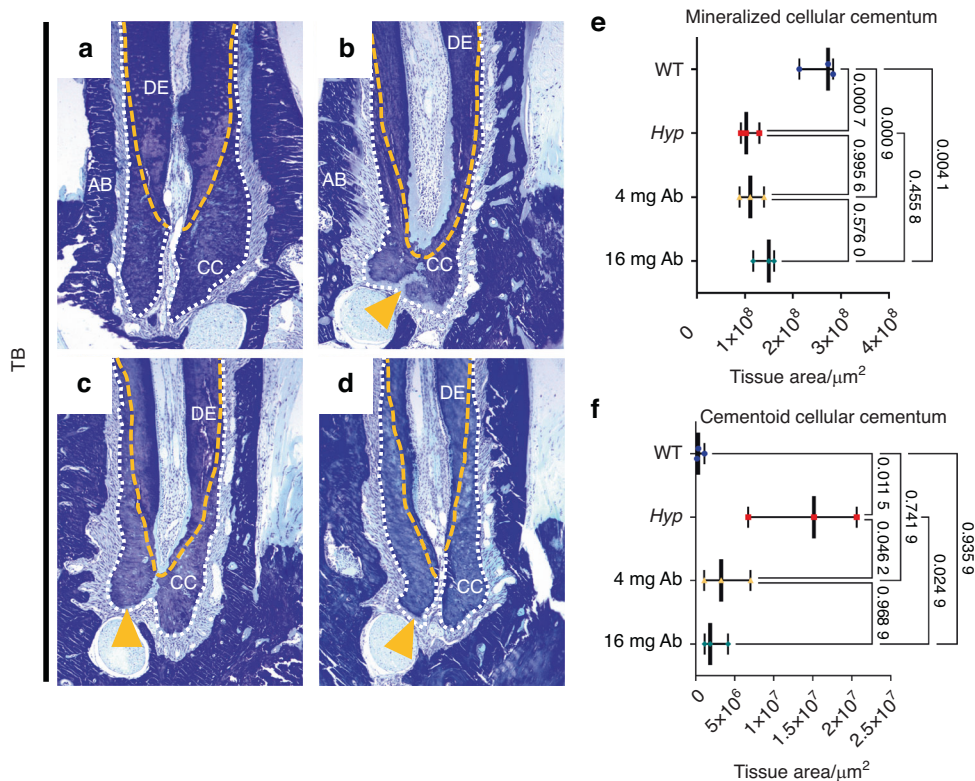

Fig. 5 Histological analyses of the impact of FGF23-mAb therapy on cellular cementum in 3-month-old *Hyp* mice. **a–d** Cementoid accumulation is observed in *Hyp* mice compared to WT mice (yellow arrow). **e–f** Histomorphometry confirms significant effect of FGF23-mAb with complete rescue of cellular cementum mineralization

treated with burosumab were less susceptible to dental abscesses than the age-matched patients who received the conventional therapy. This observation was not found in older children treated later with the biotherapy, suggesting a window of opportunity during tooth formation to positively limit the risk of abscess formation.¹⁷ Our recent retrospective study dedicated to the dental follow-up of children with XLH confirmed that burosumab improved tooth mineralization in children as it was associated with a reduction in the number of dental abscesses in comparison to the conventional treatment.²¹

Periodontium defects may lead to important loss of function including tooth protection, microbiome homeostasis, and tooth anchorage. Our histological analysis revealed altered tooth attachment in the *Hyp* mice, consistent with previous observations in mice⁹ and humans.⁶ This deficiency of the periodontium may explain the higher susceptibility to periodontal disease of adult patients with XLH.^{6,39} Here, both FGF23-mAb doses partially rescued the *Hyp* PDL attachment, with improved acellular cementum continuity associated with the restoration of BSP and OPN markers expression, leading to PDL fibers insertion to connect the alveolar bone and the tooth root. Therefore, the ability of FGF23-mAb treatment to improve acellular cementum mineralization may be driven by the adjusted expression of non-collagenous matrix proteins such as SIBLINGs, particularly BSP and OPN well-acknowledged markers of acellular cementum mineralization.²⁶ Our results demonstrated significant improvement on alveolar bone microarchitecture and mineralization, however OPN accumulation in *hyp* mice alveolar bone persists despite the anti-FGF23 treatment. These findings suggest that targeting FGF23 elevation does not fully correct extracellular matrix composition. Future studies are needed both in *Hyp* mice and, at a longer scale, in humans, to explore the impact of FGF23 inhibition on the ECM proteins present in the treated dental tissues compared to untreated animals⁴⁰ and patients.⁴¹ Overall, the benefits in the periodontium-supporting

structures observed in treated mice suggest that burosumab may decrease the susceptibility of adult patients to periodontitis. This needs to be evaluated in the longer term. In addition, improved bone quality may be critical to the clinical outcomes of orthodontic and implant treatments in XLH patients.

PHEX inactivation leads to pathological elevation of FGF23 (fibroblast growth factor 23), a hormone synthesized by osteocytes and osteoblasts. FGF23 is stimulated by the active form of vitamin D (calcitriol) and phosphate and inhibited by Dentin Matrix acidic Phosphoprotein 1 (DMP1). DMP1 binds to *PHEX* via an ASARM (Acidic Serine- and Aspartate-Rich MEPE-associated) motif resulting in the downregulation of FGF23.⁴² FGF23 can be modified in two ways: (1) Phosphorylated by FAM20c, FGF23 is cleaved by furin leading to the release of N-FGF23 and C-FGF23 fragments; (2) Glycosylated by GALNT3, intact FGF23 circulates and binds to the FGFR1 (receptor) and α -klotho (co-receptor) in renal cells. This leads to the withdrawal of the sodium/phosphate transporters NaPi2a/c from the renal epithelial cell membrane, resulting in urinary phosphate wasting. FGF23 also plays a role in vitamin D metabolism, via inhibition of CYP27B1, a 1 α -hydroxylase activating synthesis of calcitriol and upregulating 24-hydroxylase that breaks down the active form of 1,25-dihydroxyvitamin D₃.⁴³

FGF23 blocking acts neutralizing the full length of FGF23. From the dentoalveolar point of view, we believe improvements related to anti-FGF23 are related to increased local levels of phosphate and active vitamin D, which has a huge impact on cementum mineralization.^{35,44} In dentin, SIBLING proteins and pASARM may play a more important role.⁴⁵ However, the development of bone and dentin is close and start early in timeline, while deposition of cementum by cementoblasts occurs later in tooth development. Our results demonstrate complete rescue in architecture and cementum markers localization. This may be explained by the precocious time of initiation of the treatment regarding cementum formation compared to dentin. Despite the differences

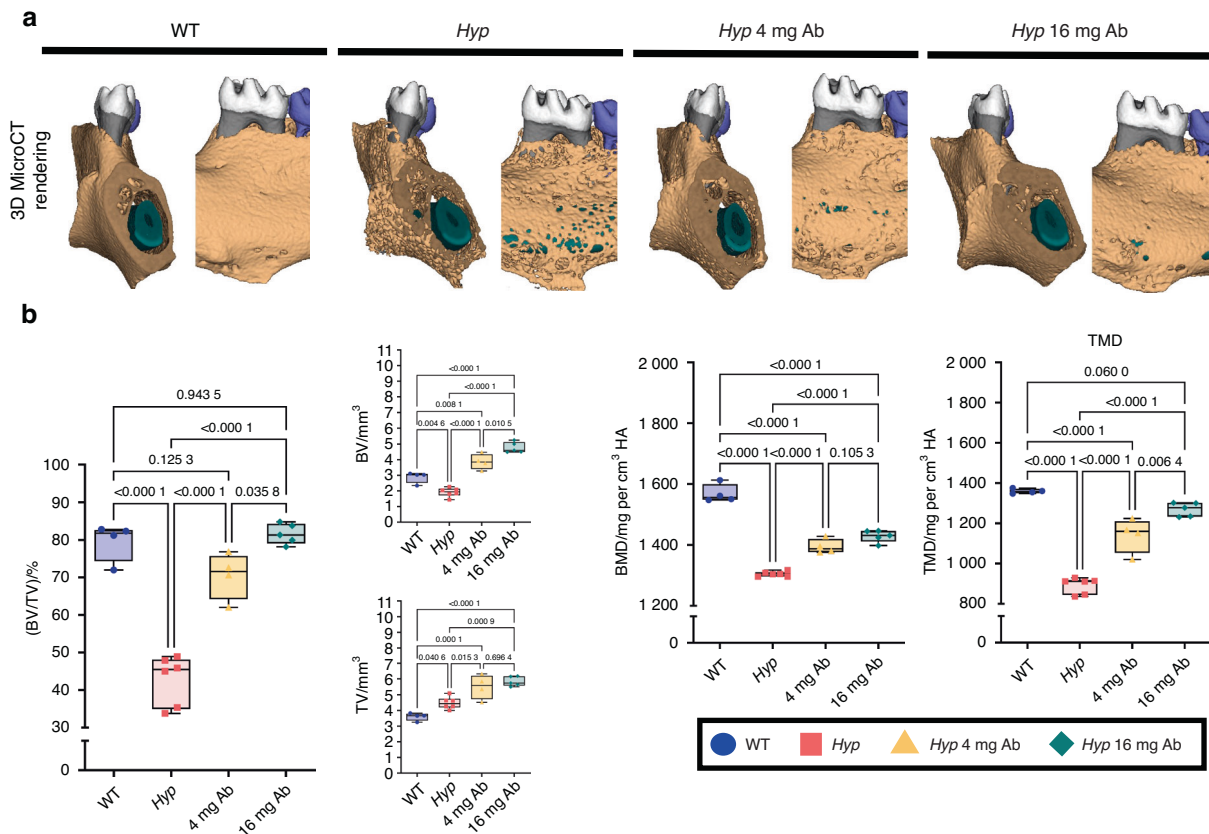

Fig. 6 Impact of FGF23-mAb treatment on alveolar bone mineralization in *Hyp* mice. **a** Three-dimensional micro-computed tomography (mCT) present mandibular alveolar bone in the first molar region. **b** Treatment with both doses of FGF23-mAb improved alveolar bone volume fraction (BV/TV), bone mineral density (BMD) and total mineral density (TMD) in *Hyp* mice

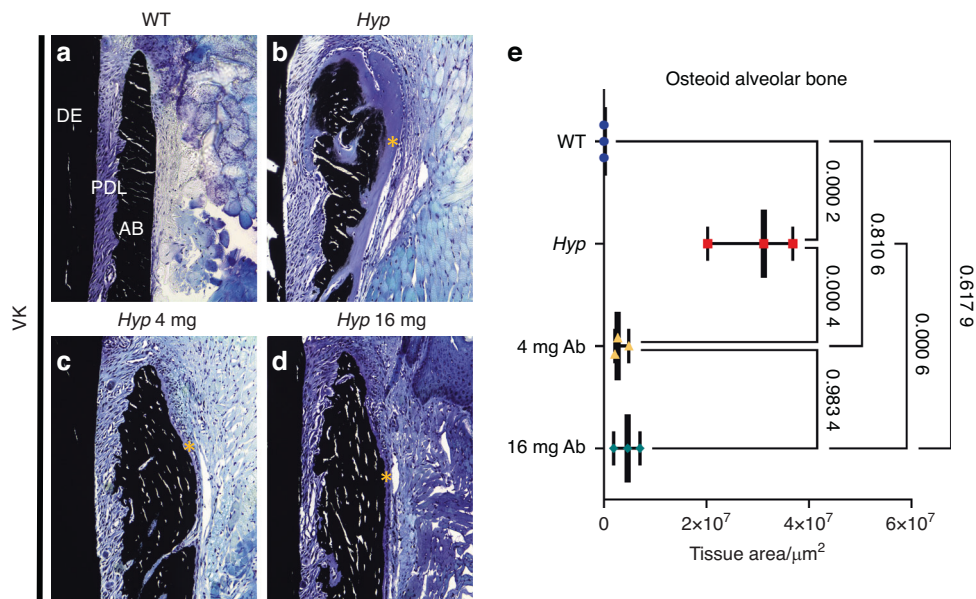

Fig. 7 Histological analyses of the impact of FGF23-mAb therapy on bone in 3-month-old *Hyp* mice. **a–d** Von Kossa staining showed poor mineralization (in dark) of the collagen matrix revealing an increased amount of osteoid (yellow*) in *Hyp* mice alveolar bone. **e** Histomorphometry analysis demonstrated considerable osteoid reduction of alveolar bone after treatment with 4 mg or 16 mg·kg⁻¹ of FGF23-mAb

between tooth (enamel, dentin, cementum) and bone development, mineralization of those tissues involves similar molecular processes and is often affected by similar molecular mechanisms. The canonical Wnt signaling pathway is associated to the

regulation of bone homeostasis⁴⁶ and odontogenic differentiation impacting dentin formation and mineralization in XLH patients.⁴⁷ In conclusion, this study showed that alveolar bone and dental tissues are highly responsive to FGF23-mAb treatment, in a dose-

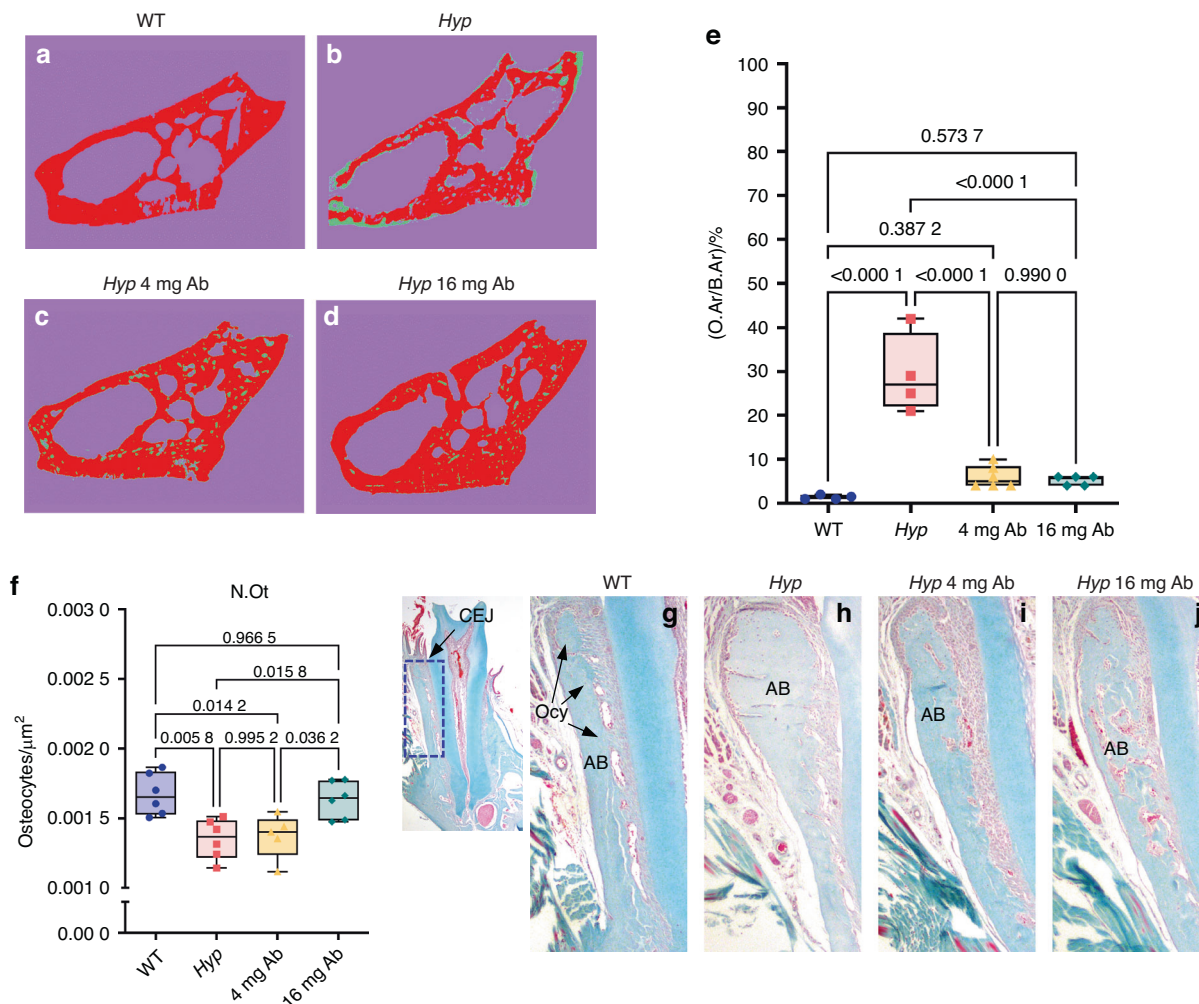

Fig. 8 Histomorphometrical analysis of alveolar bone in FGF23-mAb treated *Hyp* mice. **a–d** Undecalcified sections automate segmented to measure osteoid in mice mandibles. **e** Histomorphometry analysis demonstrated a significant reduction of osteoid area/bone area (O.Ar/B.Ar) in alveolar bone after treatment with 4 mg or 16 mg·kg⁻¹ of FGF23-mAb. **f** Alterations in osteocyte number (N.Ot) are observed in *Hyp* mice compared to WT mice, with full recovery by 16 mg·kg⁻¹ FGF23-mAb treatment. **g–j** Masson's Trichrome (MT) staining demonstrated distribution of osteocytes (Ocy) in alveolar bone and the region of interest (ROI). CEJ Cementum enamel junction

dependent manner. Substantial improvement with both 4 mg·kg⁻¹ and 16 mg·kg⁻¹ doses of FGF23-mAb in *Hyp* animals supports further studies of the underlying disease-related mechanisms together with functional approaches to challenge the treated tissues. Overall, the positive impact of FGF23-mAb on dentoalveolar features in *Hyp* mice at a short time scale heralds the efficacy of burosumab on oral tissues in humans. It is now mandatory to collect clinical data including dental and periodontal evaluation from XLH patients to confirm the benefit of this therapy on oral manifestations.

MATERIALS AND METHODS

X-Ray and Cone-beam computed tomography (CBCT)
X-ray and CBCT scans (Planmeca ProMax® 3D Max, Helsinki, Finland) were collected from two XLH patients imaged before and after burosumab treatment according to French law (loi Jardé) as detailed in the Supplementary Materials. Morphometric tooth measurements and bone analysis are detailed in the Supplementary Materials.

Mice

All animal studies were performed in accordance with Standards for Proper Conduct of Animal Experiments at Kyowa Kirin Co., Ltd., Japan and followed the Animal Research: Reporting of In Vivo Experiments

(ARRIVE) guidelines. Thirty-one mice on a C57BL/6J background were randomly (Random number calculators; GraphPad) divided into four groups $n = 3–7$ mice per group. Male *Hyp* mice from four weeks to 3 months were subcutaneously injected weekly with an FGF23-neutralizing antibody (FGF23-mAb, 4 mg·kg⁻¹ or 16 mg·kg⁻¹; Kyowa Kirin). WT and *Hyp* control littermates received PBS (-) injections weekly as a vehicle. Doses were based on previous reports that demonstrated the efficacy of anti-FGF23-mAb in mice.¹³ Serum biochemistries were analyzed before harvesting, Phospha C-Test Wako (FUJIFILM Wako Pure Chemical Corporation) kit was used to measure mice serum phosphate. Additional details are in the supplementary material (Supplementary Fig. 4).

Micro-Computed Tomography

Hemimandibles were scanned using an X-ray micro-CT device (Quantum FX Caliper, Life Sciences, Perkin Elmer, Waltham, MA, United States) at 90 kVp, 160 μA, 180 s integration time, and 10-μm voxel dimension. Analyses were performed as previously described^{23,48} for $n = 4–6$ samples per experimental group.

Histology

Hemimandibles were demineralized ($n = 4–6$ mice per group) in 4% EDTA solution, then embedded in paraffin for 6-μm serial sectioning.

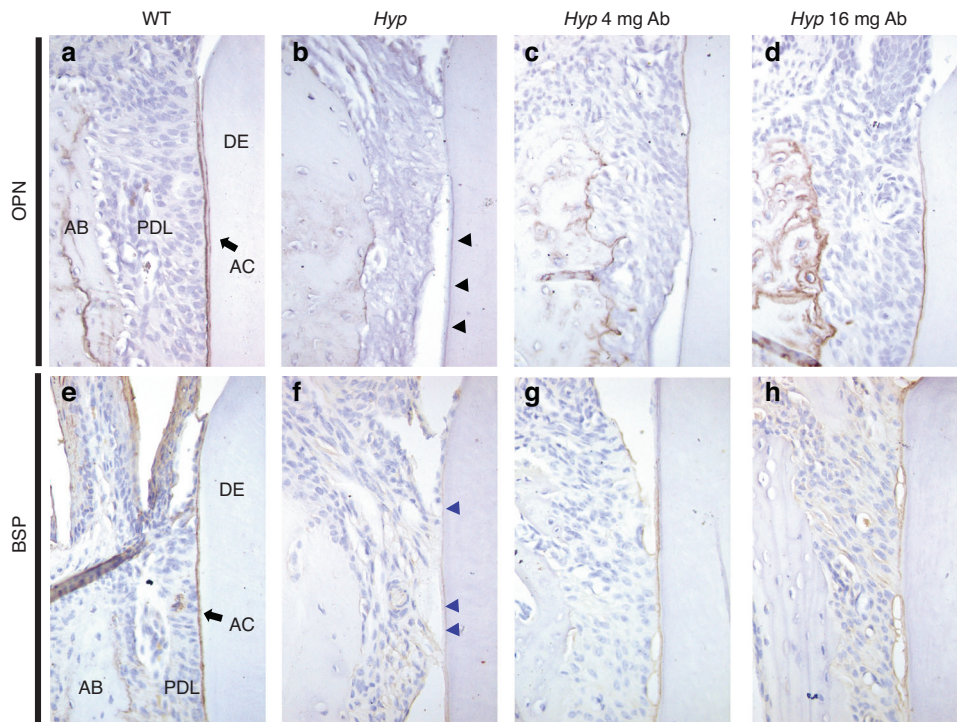

Fig. 9 Expression of bone and cementum markers in FGF23-mAb treated *Hyp* mice. **a–d** Osteopontin (OPN) is a marker of acellular cementum (AC) and alveolar bone (AB), and all groups presented OPN staining on root surfaces, even though *Hyp* mice have a defective pattern (black arrows). Both treatments showed improved localization of OPN in acellular cementum. OPN is not similarly distributed in *Hyp* versus WT alveolar bone, and OPN is present in *Hyp* mice alveolar bone with both doses of treatment, showing a localization at the bone surface and around osteocytes. **e–h** Bone sialoprotein (BSP) is a marker of AC and AB. AC defects in *Hyp* mice are shown as irregular BSP staining (purple arrows), however, both 4 mg or 16 mg·kg⁻¹ of FGF23-mAb improve BSP localization on root dentin surfaces

Coronal sections were stained by Masson's trichrome, toluidine blue, or picosirius red.⁹ Undecalcified samples ($n = 3$ mice per group) were embedded in methyl methacrylate (Merck, Rahway, NJ) and 4- μm thickness sections were obtained. Non-decalcified Von Kossa staining was performed for bone/osteoid and cementum/cementoid measurements as detailed in the Supplementary Materials. Histomorphometry for bone, cementum and predentin and immunohistochemistry (IHC) are described in the Supplementary Materials. All the measurements were performed by two blind evaluators.

Statistical analysis

Data were checked for normality and equal variance and analyzed using one-way analysis of variance (ANOVA) with post hoc Tukey test and clinical data was analyzed using paired t test (Prism version 9.0; GraphPad Software), where $P < 0.05$ was considered statistically significant.

DATA AVAILABILITY

All data associated with this study are presented in the paper.

ACKNOWLEDGEMENTS

This work was supported by the Agence Nationale de la Recherche grant Hyposkel 18-CE14-0018-01 to C Bardet. E Lira dos Santos was supported by the Fondation pour la Recherche Médicale (SPF202209015771). In vivo imaging was performed at the Life Imaging Facility of Université Paris Cité (Plateforme d'Imagerie du Vivant (PIV)), supported by France Life Imaging (grant ANR-11-INBS-0006) and Infrastructures Biologie-Santé, and DIM Thérapie Génique.

AUTHOR CONTRIBUTIONS

E.J.L.S. and K.N. contributed to data acquisition, analysis, and interpretation, drafted and critically revised the manuscript. J.P., A.H. and M.B.D. contributed to data

acquisition and critically revised the manuscript. V.Z. and A.L. contributed to data interpretation and critically revised the manuscript. C.C., T.S. and C.B. contributed to conception, design, data acquisition, analysis, and interpretation, drafted and critically revised the manuscript. All authors gave final approval and agreed to be accountable for all aspects of the work.

ADDITIONAL INFORMATION

Supplementary information The online version contains supplementary material available at <https://doi.org/10.1038/s41368-023-00259-8>.

Competing interests: K.N., A.H. and T.S. are industry scientists at Kyowa Kirin. A.L. reports a research grant from Kyowa Kirin, honoraria, and consulting fees from Pfizer, Novonordisk, Merck Serono and Sandoz, unrelated to this work. M.B.D. reports a research grant and honoraria from Kyowa Kirin. C.C. reports a research collaborative grant from Kyowa Kirin for URP2496 related to this work, and consulting fees from Novonordisk for URP2496 unrelated to this work. The other authors report no conflicts of interest.

REFERENCES

- Carpenter, T. O., Imel, E. A., Holm, I. A., Jan de Beur, S. M. & Insogna, K. L. A clinician's guide to X-linked hypophosphatemia. *J. Bone Min. Res.* **26**, 1381–1388 (2011).
- Hennig, S. et al. A gene (PEX) with homologies to endopeptidases is mutated in patients with X-linked hypophosphatemic rickets. The HYP Consortium. *Nat. Genet.* **11**, 130–136 (1995).
- Zhukouskaya, V. V. et al. Increased prevalence of overweight and obesity in children with x-linked hypophosphatemia. *Endocr. Connect.* **9**, 144–153 (2020).
- Chaussain-Miller, C. et al. Dental abnormalities in patients with familial hypophosphatemic vitamin D-resistant rickets: prevention by early treatment with 1-hydroxyvitamin D. *J. Pediatr.* **142**, 324–331 (2003).
- Haffner, D. et al. Clinical practice recommendations for the diagnosis and management of X-linked hypophosphataemia. *Nat. Rev. Nephrol.* **15**, 435–455 (2019).
- Biosse Duplan, M. et al. Phosphate and vitamin D prevent periodontitis in X-Linked Hypophosphatemia. *J. Dent. Res.* **96**, 388–395 (2017).

7. Chaussain-Miller, C. et al. Dentin structure in familial hypophosphatemic rickets: benefits of vitamin D and phosphate treatment. *Oral. Dis.* **13**, 482–489 (2007).
8. Connor, J. et al. Conventional therapy in adults with X-Linked hypophosphatemia: effects on enthesopathy and dental disease. *J. Clin. Endocrinol. Metab.* **100**, 3625–3632 (2015).
9. Cozac, B. R. et al. Tissue-specific mineralization defects in the periodontium of the Hyp mouse model of X-linked hypophosphatemia. *Bone* **103**, 334–346 (2017).
10. Foster, B. L. et al. Tooth root dentin mineralization defects in a mouse model of hypophosphatemia. *J. Bone Min. Res.* **28**, 271–282 (2013).
11. Linglart, A. et al. Therapeutic management of hypophosphatemic rickets from infancy to adulthood. *Endocr. Connect* **3**, R13–R30 (2014).
12. Trombetti, A. et al. Interdisciplinary management of FGF23-related phosphate wasting syndromes: a consensus statement on the evaluation, diagnosis and care of patients with X-linked hypophosphatemia. *Nat. Rev. Endocrinol.* **18**, 366–384 (2022).
13. Aono, Y. et al. Therapeutic effects of anti-FGF23 antibodies in hypophosphatemic rickets/osteomalacia. *J. Bone Miner. Res.* **24**, 1879–1888 (2009).
14. Yamazaki, Y. et al. Anti-FGF23 neutralizing antibodies show the physiological role and structural features of FGF23. *J. Bone Miner. Res.* **23**, 1509–1518 (2008).
15. Carpenter, T. O. et al. Randomized trial of the anti-FGF23 antibody KRN23 in X-linked hypophosphatemia. *J. Clin. Investig.* **124**, 1587–1597 (2014).
16. Carpenter, T. O. et al. Burosumab therapy in children with X-Linked Hypophosphatemia. *N. Engl. J. Med.* **378**, 1987–1998 (2018).
17. Ward, L. M. et al. Effect of burosumab compared with conventional therapy on younger vs older children with X-linked hypophosphatemia. *J. Clin. Endocrinol. Metab.* **107**, e3241–e3253 (2022).
18. Linglart, A. et al. Sustained efficacy and safety of burosumab, a monoclonal antibody to FGF23, in children with X-Linked hypophosphatemia. *J. Clin. Endocrinol. Metab.* **107**, 813–824 (2022).
19. Fratzi-Zelman, N. et al. Bone matrix mineralization and response to burosumab in adult patients with X-Linked hypophosphatemia: results from the phase 3, single-arm international trial. *J. Bone Min. Res.* **37**, 1665–1678 (2022).
20. Insogna, K. L. et al. Burosumab improved histomorphometric measures of osteomalacia in adults with X-Linked hypophosphatemia: a phase 3, single-arm, international trial. *J. Bone Min. Res.* **34**, 2183–2191 (2019).
21. Gadion, M. et al. Burosumab and dental abscesses in children with X-linked hypophosphatemia. *JBMR* **6**, e10672 (2022).
22. Brener, R., Zeitlin, L., Leenthal, Y. & Brener, A. Dental health of pediatric patients with X-linked hypophosphatemia (XLH) after three years of burosumab therapy. *Front. Endocrinol.* **13**, 947814 (2022).
23. Lira dos Santos, E. J. et al. Effects of active vitamin D or FGF23 antibody on Hyp mice dentoalveolar tissues. *J. Dent. Res.* **100**, 1482–1491 (2021).
24. Kamenicky, P. et al. Benefit of burosumab in adults with X-linked hypophosphatemia (XLH) is maintained with long-term treatment. *RMD Open* **9**, e002676 (2023).
25. Imel, E. A. et al. Burosumab versus phosphate/active vitamin D in pediatric X-Linked Hypophosphatemia: a sub-group analysis by dose level. *J. Clin. Endocrinol. Metab.* **108**, 2990–2998 (2023).
26. Foster, B. L. et al. Mineralization defects in cementum and craniofacial bone from loss of bone sialoprotein. *Bone* **78**, 150–164 (2015).
27. Foster, B. L. et al. Osteopontin regulates dentin and alveolar bone development and mineralization. *Bone* **107**, 196–207 (2018).
28. Zhang, H. et al. Dentoalveolar defects in the Hyp mouse model of X-linked hypophosphatemia. *J. Dent. Res.* **99**, 419–428 (2020).
29. Eicher, E. M., Southard, J. L., Scriver, C. R. & Glorieux, F. H. Hypophosphatemia: mouse model for human familial hypophosphatemic (vitamin D resistant) rickets. *Proc. Natl. Acad. Sci. USA* **73**, 4667–4671 (1976).
30. Faraji-Bellée, C.-A. et al. Development of enthesopathies and joint structural damage in a murine model of X-Linked hypophosphatemia. *Front. Cell Dev. Biol.* **8**, 1–13 (2020).
31. Lira Dos Santos, E. J. et al. Cementocyte alterations associated with experimentally induced cellular cementum apposition in Hyp mice. *J. Periodontol.* **92**, 116–127 (2021).
32. Clayton, D. et al. Mineralization defects in the primary dentition associated with X-Linked hypophosphatemic rickets. *JBMR* **5**, 1–11 (2021).
33. Opsahl Vital, S. et al. Tooth dentin defects reflect genetic disorders affecting bone mineralization. *Bone* **50**, 989–997 (2012).
34. Chesher, D. et al. Outcome of adult patients with X-linked hypophosphatemia caused by PHEX gene mutations. *J. Inherit. Metab. Dis.* **41**, 865–876 (2018).
35. Foster, B. L., Nociti, F. H. & Somerman, M. J. The rachitic tooth. *Endocr. Rev.* **35**, 1–34 (2014).
36. Boukpepsi, T. et al. Osteopontin and the dento-osseous pathobiology of X-linked hypophosphatemia. *Bone* **95**, 151–161 (2017).
37. Imel, E. A. et al. Burosumab versus conventional therapy in children with X-linked hypophosphatemia: a randomised, active-controlled, open-label, phase 3 trial. *Lancet* **393**, 2416–2427 (2019).
38. Insogna, K. L. et al. A randomized, double-blind, placebo-controlled, Phase 3 trial evaluating the efficacy of Burosumab, an Anti-FGF23 antibody, in adults with X-Linked hypophosphatemia: week 24 primary analysis. *J. Bone Miner. Res.* **33**, 1383–1393 (2018).
39. Ye, L., Zhang, S., Ke, H., Bonewald, L. F. & Feng, J. Q. Periodontal breakdown in the Dmp1 null mouse model of hypophosphatemic rickets. *J. Dent. Res.* **87**, 624–629 (2008).
40. Barros, N. M. T. et al. Proteolytic processing of osteopontin by PHEX and accumulation of osteopontin fragments in Hyp mouse bone, the murine model of X-linked hypophosphatemia. *J. Bone Min. Res.* **28**, 688–699 (2013).
41. Boukpepsi, T. et al. Dentin alteration of deciduous teeth in human hypophosphatemic rickets. *Calcif. Tissue Int.* **79**, 294–300 (2006).
42. Lafage-Proust, M.-H. What are the benefits of the anti-FGF23 antibody burosumab on the manifestations of X-linked hypophosphatemia in adults in comparison with conventional therapy? A review. *Ther. Adv. Rare Dis.* **3**, 26330040221074704 (2022).
43. Rowe, P. S. N. Regulation of bone-renal mineral and energy metabolism: the PHEX, FGF23, DMP1, MEPE ASARM pathway. *Crit. Rev. Eukaryot. Gene Expr.* **22**, 61–86 (2012).
44. Nociti, F. H. et al. Cementum: a phosphate-sensitive tissue. *J. Dent. Res.* **81**, 817–821 (2002).
45. Salmon, B. et al. MEPE-derived ASARM peptide inhibits odontogenic differentiation of dental pulp stem cells and impairs mineralization in tooth models of X-linked hypophosphatemia. *PLoS One* **8**, e56749 (2013).
46. Baron, R. & Kneissel, M. WNT signaling in bone homeostasis and disease: from human mutations to treatments. *Nat. Med.* **19**, 179–192 (2013).
47. Guirado, E. et al. Wnt pathway inhibitors are upregulated in XLH dental pulp cells in response to odontogenic differentiation. *Int. J. Oral. Sci.* **15**, 13 (2023).
48. Chavez, M. B. et al. Guidelines for micro-computed tomography analysis of rodent dentoalveolar tissues. *JBMR* **5**, e10474 (2021).



Open Access This article is licensed under a Creative Commons Attribution 4.0 International License, which permits use, sharing, adaptation, distribution and reproduction in any medium or format, as long as you give appropriate credit to the original author(s) and the source, provide a link to the Creative Commons license, and indicate if changes were made. The images or other third party material in this article are included in the article's Creative Commons license, unless indicated otherwise in a credit line to the material. If material is not included in the article's Creative Commons license and your intended use is not permitted by statutory regulation or exceeds the permitted use, you will need to obtain permission directly from the copyright holder. To view a copy of this license, visit <http://creativecommons.org/licenses/by/4.0/>.

© The Author(s) 2023